

UPDATE IN RADIOLOGY

# Acute mesenteric ischemia: A review of the main imaging techniques and signs<sup>☆</sup>



R. Navas-Campo<sup>a,\*</sup>, L. Moreno-Caballero<sup>a</sup>, A. Ezponda Casajús<sup>b</sup>, D. Ibáñez Muñoz<sup>a</sup>

<sup>a</sup> Hospital Clínico Universitario Lozano Blesa, Zaragoza, Spain

<sup>b</sup> Clínica Universidad de Navarra, Navarra, Pamplona, Spain

Received 27 January 2019; accepted 11 February 2020

## KEYWORDS

Acute mesenteric ischaemia;  
Occlusive (arterial) mesenteric ischaemia;  
Mesenteric venous thrombosis;  
Non-occlusive mesenteric ischaemia;  
Multidetector computed tomography

## PALABRAS CLAVE

Isquemia mesentérica aguda;  
Isquemia mesentérica oclusiva arterial;  
Trombosis venosa mesentérica;

**Abstract** Acute mesenteric ischaemia is an abdominal emergency because reduced blood flow to bowel loops rapidly leads to irreversible necrosis and death.

This paper reviews the different conditions (arterial, venous, low-flow states) that can result in reduced blood flow to bowel loops.

Since the clinical and laboratory findings are nonspecific, imaging tests play an important role in the diagnosis of mesenteric ischaemia. Multidetector computed tomography is the first-choice technique for the initial workup in cases of suspected acute mesenteric ischaemia because it can rule out other causes of acute abdominal pain. It is important to know the characteristic radiological signs of this entity, because early diagnosis is essential to prevent progression to life-threatening intestinal necrosis.

© 2020 SERAM. Published by Elsevier España, S.L.U. All rights reserved.

## Isquemia mesentérica aguda: Revisión de las principales técnicas y signos radiológicos

**Resumen** La isquemia mesentérica aguda constituye una urgencia abdominal con elevada mortalidad, debido al escaso tiempo que transcurre desde la disminución del flujo vascular a las asas intestinales hasta la instauración de una necrosis intestinal irreversible.

Esta disminución del flujo puede deberse a diferentes causas, objeto de revisión de este estudio (arteriales, venosas y estados de bajo gasto).

<sup>☆</sup> Please cite this article as: Navas-Campo R, Moreno-Caballero L, Ezponda Casajús A, Ibáñez Muñoz D. Isquemia mesentérica aguda. Revisión de las principales técnicas y signos radiológicos. Radiología. 2020;62:336–348.

\* Corresponding author.

E-mail address: [raquelnavascampo@gmail.com](mailto:raquelnavascampo@gmail.com) (R. Navas-Campo).

Isquemia  
mesentérica no  
oclusiva;  
Tomografía  
computarizada  
multidetector

Las pruebas de imagen tienen un importante papel en su diagnóstico, ya que ni los síntomas ni las pruebas de laboratorio son específicos. La tomografía computarizada multidetector (TCMD) es la técnica de imagen inicial de elección para el diagnóstico de sospecha de la isquemia mesentérica aguda y permite excluir otras causas de dolor abdominal agudo. Es importante conocer los signos radiológicos típicos de esta enfermedad, ya que resulta imprescindible su reconocimiento precoz para evitar la progresión de la enfermedad a necrosis intestinal, que puede poner en riesgo la vida del paciente.

© 2020 SERAM. Publicado por Elsevier España, S.L.U. Todos los derechos reservados.

## Introduction

Acute mesenteric ischaemia (AMI) is an uncommon condition that constitutes one of the abdominal emergencies with the worst prognosis. Its incidence increases with age and seems to be equal in men and women.<sup>1</sup> It represents approximately one in every 1000 patients admitted to hospital for acute care.<sup>2-5</sup> Its mortality rate is around 40–80%,<sup>6-8</sup> due to the difficulty of early detection and the limited time that elapses between the decrease in vascular flow to the intestinal loops and the development of irreversible intestinal necrosis.<sup>3,4,9</sup> The prognosis for these patients depends on the time to diagnosis and initiation of treatment. A delay in diagnosis of 24h decreases survival rates by up to 20%.<sup>10</sup> Therefore, early diagnosis and rapid management are essential.<sup>11-13</sup> In this regard, imaging tests play an important role, since, as shall be seen later on, neither symptoms nor laboratory tests are specific. At present, multidetector computed tomography (MDCT) is the initial imaging technique of choice for the diagnosis of suspected AMI and, in addition, enables other causes of acute abdominal pain to be ruled out.

## Aetiology

The most common cause of AMI is arterial, such as mesenteric artery embolism (MAE) (Fig. 1A) and mesenteric artery thrombosis (MAT) (Fig. 1B); other less common causes are venous, such as mesenteric vein thrombosis (MVT) (Figs. 2 and 3), and low-output states such as non-occlusive mesenteric ischaemia (NOMI) (Fig. 4). There are other causes of AMI that should also be borne in mind, such as vasculitis, arterial dissection, internal hernias (Fig. 5), adhesions (Fig. 6), volvulus and mesenteric trauma.<sup>14</sup>

## Anatomy

Knowledge of intestinal vascular anatomy is essential for proper diagnosis of AMI. The gastrointestinal system is supplied by three main arteries that are branches of the abdominal aorta: the coeliac trunk, the superior mesenteric artery (SMA) and the inferior mesenteric artery (IMA).<sup>15-17</sup> The coeliac trunk supplies blood to the distal oesophagus and the second segment of the duodenum; the SMA supplies the third and fourth segments of the duodenum, the jejunum, the ileum, and the proximal colon up to the splenic flexure; and the IMA supplies the distal colon from the splenic

flexure to the superior rectum. The branches of the internal iliac arteries and the medial and inferior rectal arteries supply the distal rectum<sup>16</sup> (Table 1).

There are a number of collateral branches between these three vessels; they are the pancreaticoduodenal artery, a branch of the common hepatic artery that provides collateral circulation between the coeliac trunk and the SMA; the marginal artery of Drummond; and the arc of Riolan. The latter two are collateral routes between the SMA and the IMA.<sup>18</sup> The greatest risk of ischaemia is in the border areas between the two routes as they are poorly vascularised areas. These are located at the splenic flexure (Griffith's point), the ileocaecal junction and the rectosigmoid junction (Sudeck's point).<sup>19,20</sup>

The superior mesenteric vein (SMV) and the inferior mesenteric vein (IMV) are responsible for venous return. The SMV provides venous drainage of the small intestine and the proximal colon, whereas the IMV provides venous return from the descending colon and the rectum.<sup>21,22</sup> The latter drains into the splenic vein, which joins the SMV, and the three together form the portal vein.<sup>23</sup> In contrast with arterial collateral circulation, there is venous collateral circulation between the mesenteric veins and the systemic circulation, but it cannot offset acute thrombosis of the SMV or portal vein.<sup>24</sup>

## Stages of ischaemia

Acute intestinal ischaemia is divided into three stages according to degree of intestinal wall impairment.<sup>25</sup> Stage 1 (reversible disease) is characterised by necrosis, erosions, ulcerations, oedema and bleeding in the mucosa.<sup>26,27</sup> It can resolve spontaneously without sequelae. Stage 2 represents the spread of the necrosis towards the submucosal and muscularis propria layers. Resolution in this stage may give rise to fibrotic stenosis.<sup>28,29</sup> Stage 3 involves all three layers of the intestinal wall (transmural necrosis) and is associated with a high mortality rate.<sup>30</sup>

## Epidemiology and risk factors

The epidemiological characteristics and risk factors associated with the different aetiologies of AMI are very important in guiding the suspected diagnosis (Table 2).

Arterial embolism is the most common cause of AMI and accounts for 40–50% of all cases.<sup>31-33</sup> The main risk factors include atrial fibrillation, recent myocardial infarction,



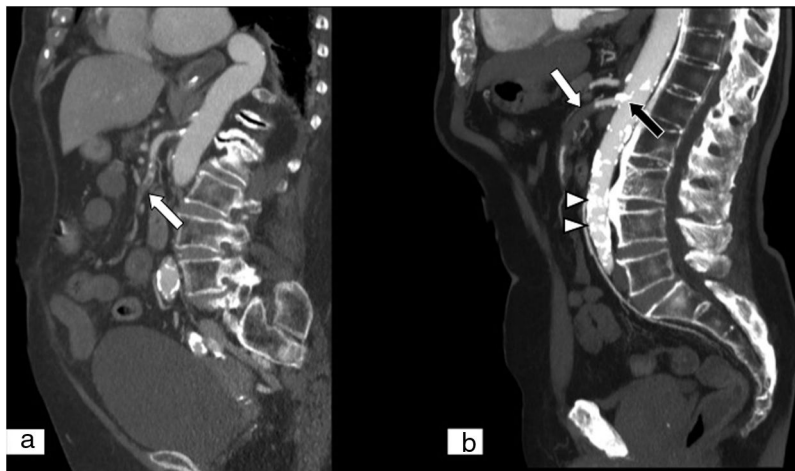

**Figure 1** Mesenteric ischaemia of arterial origin. (A) Embolism of the superior mesenteric artery. Multiplanar reconstruction (MPR) on a sagittal plane in an abdominal and pelvic computed tomography (CT) scan with iodinated intravenous contrast in an arterial phase showing an embolus inside the superior mesenteric artery (white arrow), distal to the origin of the artery. (B) Thrombosis of the superior mesenteric artery. MPR on a sagittal plane in an abdominal and pelvic computed tomography (CT) scan with iodinated intravenous contrast in an arterial phase showing the presence of a thrombus in the main trunk of the superior mesenteric artery (white arrow) involving the first 2–3 cm from the origin of the artery. In addition, an atheromatous load greater than that seen in an embolic condition is visualised and striking calcifications due to atherosclerotic changes at the origins of the superior mesenteric artery (black arrow) and the abdominal aortic artery (white arrow tips) are observed.



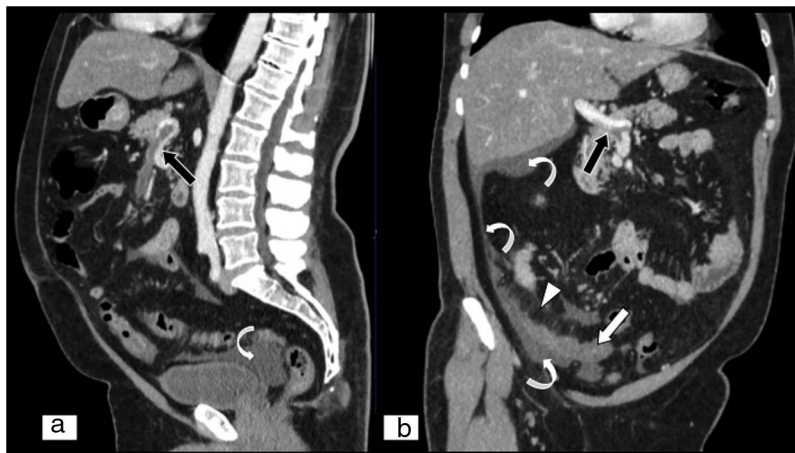

**Figure 2** Mesenteric ischaemia of venous origin. (A) MPR on a sagittal plane in an abdominal and pelvic computed tomography (CT) scan. (B) MPR on an oblique coronal plane in an abdominal and pelvic CT scan, both with iodinated intravenous contrast in a portal phase. Filling defect of the superior mesenteric vein extending towards the proximal end of the portal vein (black arrows). Loops of small intestine with decreased parietal uptake (white arrow), engorgement of mesenteric vessels and increased density or striation of fat due to oedema are seen (white arrow tip). Free fluid is also seen in the right paracolic gutter, perihepatic space and pelvis (curved white arrow).

congestive heart failure, cardiomyopathies and embolisms due to aortic lesion or atherosclerosis.<sup>15,34</sup> The SMA is the artery most commonly seen to be affected due to its minimal angulation where it branches from the aorta compared to the angulation of the coeliac trunk and the IMA. Embolisms often lodge distal to the origin of the first jejunal branches and of the medial colic artery.<sup>10,35</sup> This presents a classic pattern of ischaemia that spares both the proximal small intestine and the proximal colon.<sup>10,13</sup>

Arterial thrombosis accounts for approximately 25–30% of cases of AMI.<sup>7,36</sup> The main risk factors are atherosclerotic

disease and dyslipidaemia, followed by hypertension, diabetes, dehydration, antiphospholipid syndrome and oestrogen therapy. The pattern of intestinal infarction is more extensive than in MAE, and neither the proximal small intestine nor the proximal colon is spared. This widespread impairment is due to the involvement of the origin of the SMA,<sup>15</sup> proximal to the medial colic artery and to the jejunal arteries.

MVT accounts for 5–10% of all cases of AMI.<sup>8,25</sup> It may occur in younger populations compared to other causes.<sup>23</sup> Obstruction of venous blood flow secondary to thrombosis



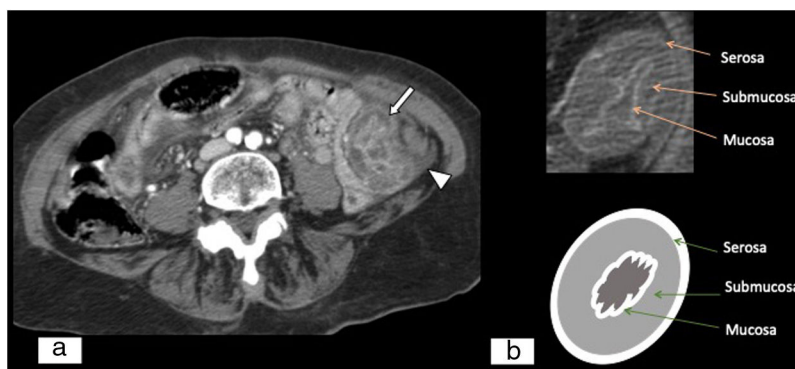

**Figure 3** Oedema of the intestinal wall due to venous thrombosis. (A) Abdominal and pelvic CT scan, axial plane, with iodinated intravenous contrast in a late arterial/early portal phase. Concentric thickening of the intestinal wall at the expense of the submucosa due to oedema thereof. Hyperuptake by the mucosa and the serosa with hypodensity of the submucosa (bull's-eye sign) (white arrow) and associated free fluid (white arrow tip). (B) Schematic image of the bull's-eye sign.



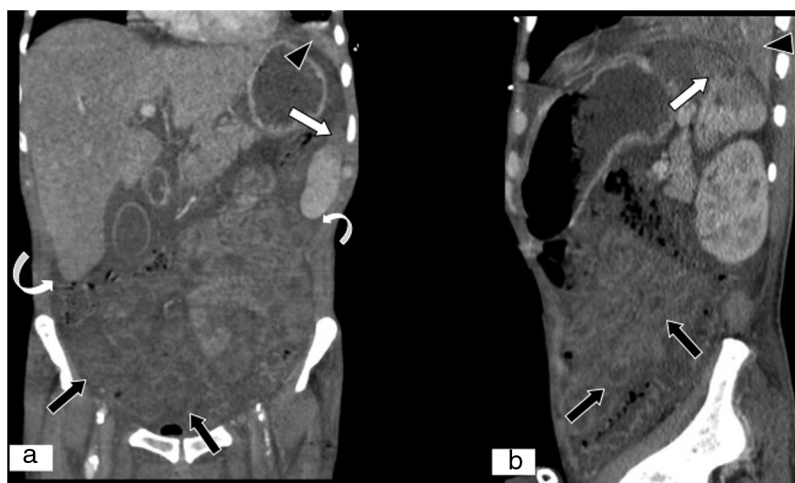

**Figure 4** Non-occlusive mesenteric ischaemia in a patient with septic shock. (A) MPR on a coronal plane. (B) MPR on a sagittal plane in an abdominal and pelvic CT scan. Decreased attenuation at the superior-lateral end of the spleen due to infarction in a context of septic shock (white arrows). Decreased parietal uptake by loops of small intestine and colon due to hypoperfusion secondary to low output due to septic shock (black arrows). Presence of free fluid (curved white arrows). Alveolar condensation in left lower lobe (black arrow tips).

**Table 1** Distribution of arterial vascularisation of the different intestinal regions and collateral circuits.

Arteria del tronco celíaco	Distribución	Colaterales
AMS	Esófago distal 2. <sup>a</sup> porción del duodeno	Tronco celíaco y AMS: • Arteria pancreaticoduodenal
	3. <sup>a</sup> y 4. <sup>a</sup> porción del duodeno Yeyuno Íleon Colon proximal (hasta la curvatura esplénica)	
AMI	Colon distal (desde la curvatura esplénica hasta recto superior)	AMS y AMI: • Arteria marginal de Drummond • Arcada de Riolano

IMA: inferior mesenteric artery; SMA: superior mesenteric artery.



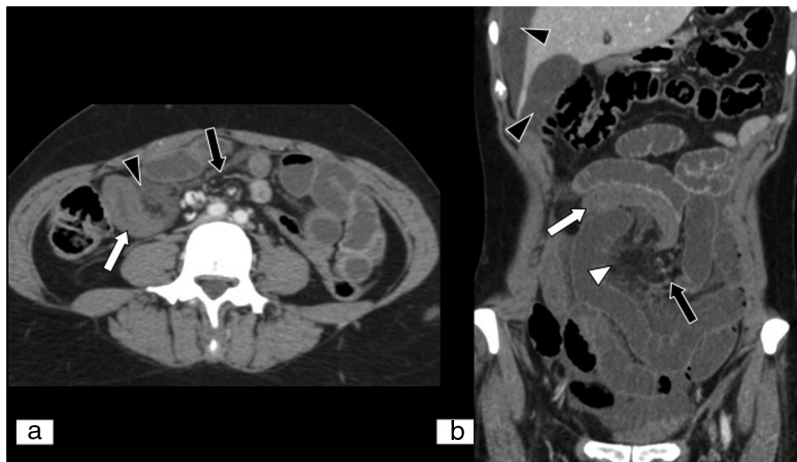

**Figure 5** Acute mesenteric ischaemia secondary to internal hernia. Abdominal and pelvic CT scan on an axial plane (A) and MPR reconstruction on a coronal plane of an abdominal and pelvic CT scan (B), both with iodinated intravenous contrast in a portal phase. Loops of small intestine showing parietal thickening and lesser contrast uptake (white arrows), as well as free fluid (black arrow tips) and engorgement of mesenteric vessels, and increased density or striation of fat due to oedema (white arrow tip). Mesenteric vessels with disturbance (black arrows) are seen, due to the presence of an internal hernia.



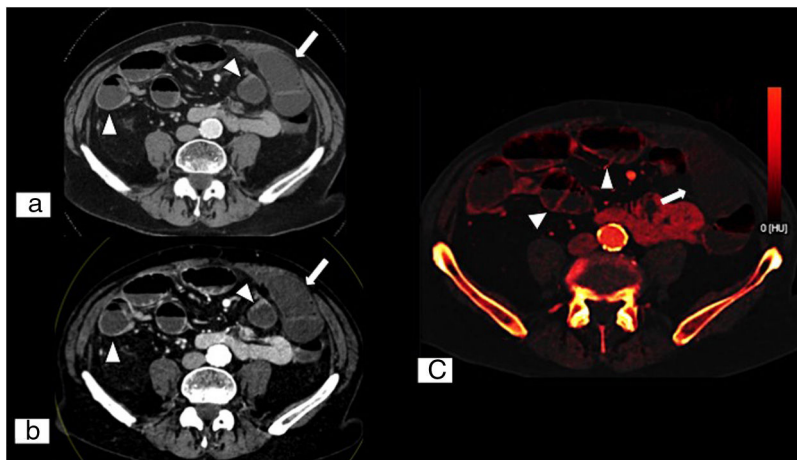

**Figure 6** Acute mesenteric ischaemia secondary to adhesions. Abdominal and pelvic dual energy CT on an axial plane with intravenous contrast in a portal phase (A), low-kilovoltage (40 KeV) single energy image on an axial plane (B) and iodine map on an axial plane (C). These show lesser contrast uptake in the ischaemic loops (white arrows) compared to other loops with normal perfusion (tips of white arrows), with no obvious parietal thickening. Compared to conventional CT, low-kilovoltage single energy imaging enables tissues that exhibit iodine uptake to stand out more, which facilitates detection of areas of poorly perfused tissues. (Image courtesy of Marta Calvo Imirizaldu and Isabel Vivas Pérez, Radiology Department, Clínica Universidad de Navarra).

causes intestinal wall oedema and luminal distension; this increases pressure, which decreases arterial blood flow and consequently leads to intestinal ischaemia.<sup>37</sup> It is often associated with hypercoagulability syndromes, such as antiphospholipid antibody syndrome, protein C and protein S deficiency, polycythemia vera, and factor V Leiden mutation, and with hypercoagulable states, such as pregnancy and use of oral contraceptives. Other less common causes are underlying inflammatory diseases such as vasculitis, infectious causes such as enterocolic lymphocytic phlebitis,<sup>38–40</sup> neoplasms, chronic kidney failure, cirrhosis and portal hypertension.<sup>15</sup> It is deemed idiopathic in 21–49% of cases.<sup>41</sup>

NOMI is often seen in patients of advanced age, and is responsible for approximately 20–30% of cases of AMI.<sup>1,42</sup>

Unlike the above-mentioned disorders, it is an acute disorder of the mesenteric circulation not caused by organic occlusion of the blood vessels<sup>43</sup> that often persists even after the precipitating event is corrected.<sup>42</sup> In terms of pathogenesis, NOMI is believed to arise from a combination of low cardiac output and vasoconstriction. Underlying diseases and risk factors include shock, dialysis, heart disorders, long-term extracorporeal circulation, postoperative stress, use of certain drug treatments (catecholamines, digitalis drugs and diuretics), arrhythmias, burns, diabetes, pancreatitis, dehydration and hypovolaemia.<sup>37</sup> This condition is characterised by high rates of morbidity and mortality, due to patients' advanced age and diagnostic delay.<sup>42</sup> This disease may affect the entire gastrointestinal tract (from the

**Table 2** Incidence, symptoms and risk factors by aetiology of acute mesenteric ischaemia.

Cause	Incidence	Presentation	Risk factors
MAE	40–50%	Sudden severe abdominal pain with no prodromic characteristics and a rapid progression	Atrial fibrillation Recent myocardial infarction Congestive heart failure Cardiomyopathies Embolisms due to aortic injury or atherosclerosis
MAT	25–30%	Indolent course due to collateral circulation History of abdominal angina and/or weight loss	Atherosclerosis Dyslipidaemia Hypertension Diabetes Dehydration Antiphospholipid syndrome Oestrogen therapy
MVT	5–10%	Subacute abdominal pain for a prolonged period of time with gradual progression	Hypercoagulability syndromes Pregnancy Oral contraceptives Underlying inflammatory diseases Infectious causes Neoplasms Right heart failure Chronic kidney disease Cirrhosis Portal hypertension
NOMI	20–30%	Non-specific symptoms masked by sedation, analgesia and/or mechanical ventilation	Shock Dialysis Heart disorders Long-term extracorporeal circulation Postoperative stress Drug treatments (catecholamines, digitalis drugs and diuretics) Arrhythmias Burns Diabetes Pancreatitis Dehydration Hypovolaemia

MAE: mesenteric artery embolism, NOMI: non-occlusive mesenteric ischaemia; MAT: mesenteric artery thrombosis; MVT: mesenteric vein thrombosis.

oesophagus to the rectum); therefore, impairment of the entire colon should be considered a distinctive element in the diagnosis of this condition compared to occlusive forms of ischaemia.<sup>43</sup>

## Signs and symptoms

Clinical diagnosis is difficult, since often symptoms are non-specific and the initial presentation imitates that of other abdominal conditions.<sup>44</sup> The main clinical symptom is severe abdominal pain, which may appear along with nausea, vomiting, diarrhoea, abdominal distension and blood in faeces.<sup>45,46</sup> The early phase may be characterised by an initial discrepancy between the severity of the abdominal pain and the minimal findings in the physical examination.<sup>3,8,15,21</sup> The classic triad consists of abdominal pain, haematochezia and fever, and is only observed in a third of patients.<sup>47</sup>

Patients with AMI have an abrupt onset of symptoms, without prodromes and with rapid progression.<sup>34</sup> This is because SMA occlusion is sudden, with no time for collateral circulation to develop.<sup>8,48,49</sup>

MAT has a relatively indolent course due to development of collateral circulation,<sup>8</sup> and is often associated with a history of abdominal angina and/or weight loss, which suggests chronic mesenteric ischaemia.<sup>15,37</sup> As the occlusion occurs close to the origin of the SMA, depending on the collateral circulation, often a wide range of intestinal segments is affected, and the course is rapid once complete artery occlusion occurs.<sup>37</sup>

In MVT, the onset of signs and symptoms is characterised by acute or subacute abdominal pain, which may manifest over a prolonged period with gradual progression.<sup>39</sup>

Patients with NOMI may have an insidious onset, symptoms that are non-specific and often concealed as they are usually already very seriously ill.<sup>15</sup>

## Laboratory tests

There are no specific laboratory tests for early detection of AMI.<sup>50</sup> Patients present elevated leukocytosis, metabolic acidosis, D-dimer and serum lactate, but these markers are not sensitive enough to establish or rule out the diagnosis.<sup>8</sup> According to a recent review by Evennett et al.,<sup>51</sup> the most promising plasma markers are: intestinal fatty acid binding proteins (I-FABPs) and  $\alpha$ -glutathione S-transferase (GST), which are produced in the small intestine and may be released into the bloodstream after a tissue injury;<sup>51,52</sup> and D-lactate, which is produced by intestinal bacterial organisms such as *Escherichia coli* and has been defended as a marker of bacterial translocation.<sup>53</sup> These markers may have a potential use as tools for early diagnosis in AMI, but larger-scale studies are needed to validate them and incorporate them into regular clinical practice.

## Main radiological techniques

### Plain X-ray

Plain X-ray of the abdomen is capable of detecting dilatation of the loops of the small intestine and colon, as well as, in some cases, intestinal wall oedema, intraperitoneal free gas, portal vein gas and intestinal pneumatosis.<sup>49,54</sup> However, these findings are generally identified late, often when ischaemia or intestinal infarction has already developed.<sup>55</sup> In addition, it must be borne in mind that a normal X-ray does not rule out the diagnosis.<sup>8,56</sup>

### Ultrasound

The use of ultrasound enables the coeliac trunk and the SMA to be visualised. The Doppler mode is highly specific (92–100%), but has lower sensitivity (70–89%) for identifying vascular occlusions, mainly non-occlusive thrombi and distal occlusion.<sup>54</sup> In advanced cases, intramural gas and portal vein gas may be evident. This technique is useful for narrowing down differential causes of abdominal pain,<sup>54,56</sup> but given the time needed to perform the study and its likelihood of failure, it is not recommended in the diagnosis of AMI.<sup>54</sup>

### Magnetic resonance imaging

Angiography by magnetic resonance imaging with gadolinium has also demonstrated high specificity and sensitivity for visualising stenosis or obstruction of the SMA or coeliac trunk.<sup>57</sup> This technique's main advantage over MDCT is that it does not use ionising radiation. Its limitations are its ineffectiveness in both non-occlusive forms and occlusion of distal branches,<sup>56,58,59</sup> lengthier examination time, lower spatial resolution and inability to visualise vascular calcium (atherosclerosis).<sup>34</sup>

### Mesenteric angiography

Mesenteric angiography is indicated in patients in whom AMI is strongly suspected with no clear indication for emergency

laparotomy.<sup>60</sup> Its advantages include its near-100% sensitivity and specificity, its capacity for distinguishing between occlusive and non-occlusive forms, and the fact that it enables thrombolytic drugs and arterial vasodilators to be administered.<sup>58</sup> However, it also has disadvantages, such as its invasive nature, nephrotoxic potential and high dose of radiation.<sup>60</sup>

## Computed tomography

MDCT is the initial imaging technique of choice for the diagnosis of suspected AMI, as it has high sensitivity and specificity<sup>50</sup> and, furthermore, enables other causes of acute abdominal pain to be ruled out.<sup>50</sup> MDCT has a number of advantages including a high speed of image acquisition, which minimises the artefact of intestinal movement, a large exposure field and region of coverage, and excellent patient tolerance. Its potential risks are its use of ionising radiation and nephrotoxicity as well as reactions to iodinated intravenous contrast material.<sup>23</sup> MDCT has managed to replace catheter angiography; the latter is now reserved for cases of suspected NOMI and for endovascular management.<sup>15</sup>

MDCT images are obtained from the dome of the diaphragm to the pelvis.<sup>50</sup> Different studies have proposed image acquisition with biphasic intravenous contrast (arterial and venous phase). This acquisition with contrast enables identification of thrombi in the mesenteric arteries and veins, uptake abnormalities in the intestinal wall and embolism or infarction in other organs. Additional acquisition in a phase without contrast is not essential, although it may contribute certain information, such as detection of vascular calcifications, hyperdense intravascular thrombi and intramural bleeding.<sup>15,23</sup>

The use of oral contrast material, whether positive or neutral, is not indicated in patients with AMI, since intraluminal positive contrast material impedes evaluation of intestinal wall uptake, and the frequent presence of vomiting and adynamic ileus limit the passage of the contrast material through the intestine, which delays definitive diagnosis and treatment.<sup>61</sup>

There are multiple MDCT study acquisition protocols in the specialised literature, but the most widely accepted protocol and the one that we use at our hospital (Philips Brilliance 64 system) consists of acquisition of two series following administration of iodinated intravenous contrast. The clinician administers a volume of 1.5 ml per kilogram of weight of low-osmolarity water-soluble contrast at a concentration of 370 mg/ml and a speed of 4–5 ml/s, followed by a bolus of 20 ml of normal saline. An initial arterial phase (thickness 1 mm with interval 0.75 mm) with an automated bolus tracking technique situating the measurement region of interest (ROI) in the infradiaphragmatic abdominal aorta (with a measurement threshold of 150 HU) and a second portal phase after 80 seconds have elapsed since the start of the injection.<sup>23</sup> Another option, which is used with increasing frequency (due to limited reliability depending on the patient's haemodynamic status) consists of using post-contrast injection lag times of 25 seconds for the arterial phase and 60–70 s for the portal phase.<sup>50,62</sup>



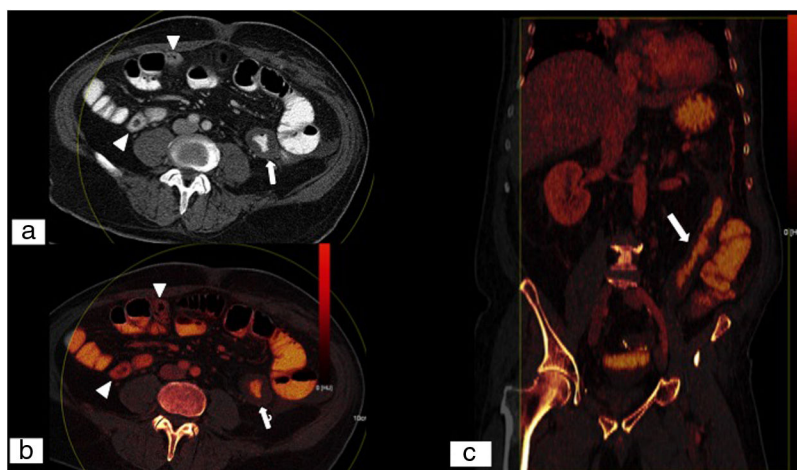

**Figure 7** Ischaemic colitis. Abdominal and pelvic CT scan with intravenous contrast in a portal phase following ingestion of oral contrast. Single energy image obtained with low kilovoltage (70 KeV) on an axial plane (A), iodine map on an axial plane (B) and MPR on a coronal plane of an iodine map (C). Despite the difficulty of assessing the intestinal wall following ingestion of oral contrast, lesser contrast uptake is seen in the thickened wall of the descending colon (white arrow) compared to the normoperfused wall of the loops in the right flank (white arrow tips), related to ischaemic colitis. Low-kilovoltage virtual single energy images increase the difference in attenuation between ischaemic segments and non-ischaemic segments compared to conventional CT. (Image courtesy of Marta Calvo Imirizaldu and Isabel Vivas Pérez, Radiology Department, Clínica Universidad de Navarra).



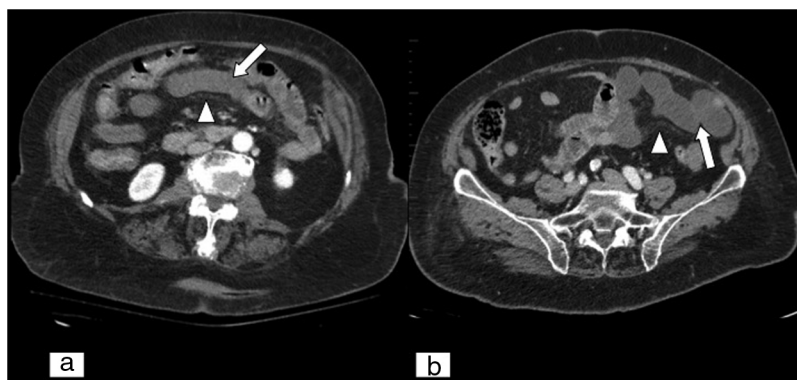

**Figure 8** Abnormality in intestinal parietal uptake. (A) Abdominal and pelvic CT scan, axial plane, with iodinated intravenous contrast in an arterial phase (A) and in a portal phase (B). Loops of small intestine with decreased parietal uptake suggestive of ischaemia of arterial origin (white arrows) and mild striation of fat due to oedema are observed (white arrow tips).

Thin slices should be used so that multiplanar reconstructions may be prepared.<sup>23</sup> Sagittal reconstructions are very useful for evaluating permeability, the origin in the aorta of the mesenteric arteries and variations therein. Acquisition of coronal reconstructions with maximum intensity projection (MIP) and volumetric representation (VR) is useful for evaluating the vascular anatomy and detecting emboli.<sup>62-64</sup> In addition, it is recommended that MDCT images be visualised with different window settings, essentially the soft-tissue window and the lung parenchyma window, which aid in recognising extraluminal gas.<sup>65</sup>

Dual energy CT (DECT), also called spectral CT, is a technique based on CT data acquisition in two different energy configurations, generally high energy (140–150 kVp) and low energy (80–100 kVp).<sup>66,67</sup> Using it to evaluate AMI increases sensitivity for detecting intestinal ischaemia through the use of low-kilovoltage virtual single energy images which increase the difference in attenuation between ischaemic

and non-ischaemic segments compared to conventional CT, and also by assessing iodine maps and iodine quantification (Figs. 6 and 7).<sup>67-69</sup> Furthermore, recent studies have shown that the radiation dose of MDCT may be similar to single energy CT, or even lower.<sup>66,70-72</sup>

### Main findings on MDCT by cause of AMI

The main findings that appear on MDCT, for the diagnosis of the different aetiologies of AMI are described below. Attenuation and intestinal wall thickness will be assessed, bearing in mind that the latter may vary not only by aetiology, but also by the course of a single process, vascular findings and the presence of abnormalities in the abdominal cavity. These findings are summarised in Table 3.



**Table 3** Findings on multidetector CT by aetiology of acute mesenteric ischaemia.

	Arterial origin	Venous origin	Non-occlusive
<b>Intestine</b>			
<i>Parietal thickness and attenuation</i>			
CT without contrast	Low attenuation if reperfusion High attenuation if intramural haemorrhage or haemorrhagic infarction	Low attenuation which indicates oedema High attenuation if intramural haemorrhage or haemorrhagic infarction	Low attenuation if reperfusion High attenuation if intramural haemorrhage or haemorrhagic infarction
CT with intravenous iodinated contrast	Thinned (as thin as paper) with absent or decreased parietal uptake If reperfusion: thickened ("bull's-eye" or "halo" sign)	Thickened ("bull's-eye" or "halo" sign)	Thinned (as thin as paper) with absent or decreased parietal uptake If reperfusion: thickened ("bull's-eye" or "halo" sign)
Location	Region distal to occlusion, which is wider in MAT (occlusion more proximal than in MAE) and which usually is accompanied by atherosclerotic changes, especially in the case of MAT	Region distal to the venous occlusion	Discontinuous and segmental involvement It may affect the entire colon, which is characteristic of this disease compared to occlusive forms of ischaemia
<b>Vascular</b>			
<i>Thrombi and/or emboli</i>			
CT with IIC	Artery filling defects	Vein filling defects	No thrombi and/or emboli present
CT without IIC	High attenuation	High attenuation	No thrombi and/or emboli present
<b>Abdominal cavity</b>			
<i>Trabeculation of mesenteric fat and ascites</i>			
	If reperfusion, infarction and/or intestinal perforation	Common findings	If transmural infarction and/or intestinal perforation
<i>Intestinal pneumatosis, portomesenteric venous gas and peritoneal free gas</i>			
	If transmural infarction and/or intestinal perforation	If transmural infarction and/or intestinal perforation	If transmural infarction and/or intestinal perforation

IIC: iodinated intravenous contrast; CT: computed tomography.

### Intestinal wall thickness

In acute artery occlusion, the intestinal wall involved looks thinner and may have the thickness of paper when ischaemia is advancing towards a transmural infarction. Only if reperfusion occurs will a thickening thereof be observed.<sup>37,43,64</sup>

In the first stage of venous occlusion, when there is still arterial flow and the intestinal wall is viable, a thickening thereof is seen. In a subsequent stage, when ischaemia progresses towards transmural infarction, the intestinal wall appears thinner. This condition usually spares the colon, unlike arterial causes.<sup>73</sup>

In NOMI, findings are similar to those observed in acute arterial ischaemia.<sup>43,61</sup>

### Attenuation of the intestinal wall

In acute ischaemia of arterial origin, arterial blood supply decreases or ceases, resulting in reduced or absent intestinal wall uptake (Fig. 8).<sup>25,63</sup> In cases in which reperfusion occurs,

the intestinal wall appears thickened and may exhibit a "halo" or "bull's-eye" appearance on MDCT images with contrast, due to mucosal and serosal uptake, and to submucosal oedema.<sup>37,43,64</sup>

In the first stage of MVT, the intestinal wall affected may show a "halo" or "bull's-eye" uptake pattern, due to uptake by the mucosa and the serosa and the absence of uptake by the submucosa and the muscularis propria (Fig. 3).<sup>23,74</sup> When transmural infarction occurs, intestinal wall uptake is absent or decreased in MDCT with contrast.<sup>73</sup>

In NOMI, MDCT with contrast shows decreased or absent uptake by the intestinal wall in the ischaemic phase (Fig. 4) or during ineffective reperfusion, whereas in the effective reperfusion phase uptake may be increased.

MDCT without contrast may show low attenuation of the intestinal wall which indicates oedema in cases in which there is reperfusion, or high attenuation which generally represents the presence of intramural haemorrhage or haemorrhagic infarction due to ineffective reperfusion.<sup>43</sup>



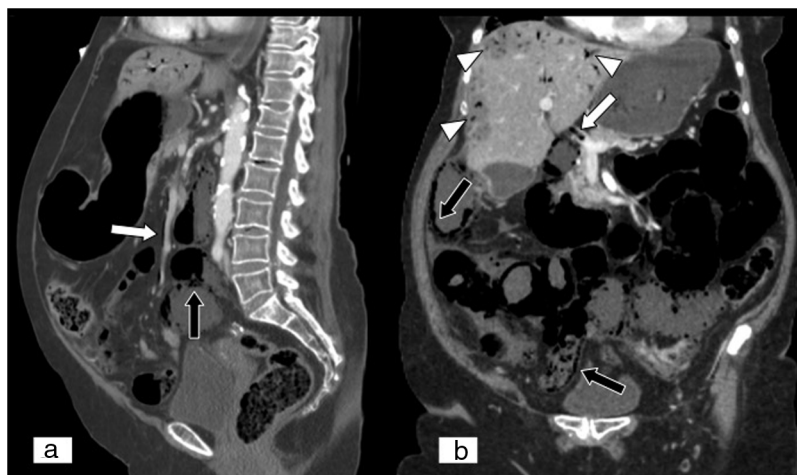

**Figure 9** Intestinal pneumatosis and portomesenteric venous gas. MPR on a sagittal plane (A) and MPR on a coronal plane (B) of an abdominal and pelvic CT scan with iodinated intravenous contrast in a portal phase. An 85-year-old patient who sought care due to abdominal distension, tympanism, diffuse abdominal pain and signs and symptoms suggestive of bowel obstruction for the past 24 h. Gas in superior and portal mesenteric veins (white arrows) extending to intrahepatic portal branches and arranged peripherally (white arrow tips), unlike the presence of gas in the bile ducts (aerobilia). Absence of uptake in the intestinal wall and pneumatosis (black arrows). All this in a context of an intestinal ischaemic process.

### Vascular findings

In MAE, emboli may have high attenuation on MDCT without contrast and may cause defects in filling close to the origin of the medial colic artery on MDCT with contrast (Fig. 1A).<sup>64</sup>

In MAT, MDCT without contrast may show calcifications due to atherosclerotic changes, and stenosis or luminal occlusion often occurs in the first 2 cm from the origin of the SMA (Fig. 1B).<sup>64</sup> Caution should be exercised in distinguishing between MAT and chronic mesenteric ischaemia, since symptoms and appearance of vascular findings on MDCT are similar, especially in cases of critical artery stenosis. The presence of abnormal findings in the intestinal wall and the surrounding mesentery are necessary for their differentiation.<sup>37</sup>

In MVT, thrombi in the mesenteric veins appear as luminal filling defects (Figs. 2 and 3),<sup>47,73,74</sup> and the vessels show an increase in normal calibre.

In an early phase of NOMI, vascular findings on MDCT overlap with those on angiography. In particular, original axial images and multiplanar reconstruction (MPR) images show an irregular narrowing of the SMA and the IMA, spasm of the arches of the mesenteric arteries and deficient intramural vessel filling.<sup>75</sup>

### Abnormalities in the abdominal cavity

In acute arterial ischaemia, trabeculation of mesenteric fat and ascites are rare early in the course of the disease; they appear when reperfusion, transmural infarction and/or intestinal perforation occur.<sup>25,63</sup> In these situations intramural gas (pneumatosis) may be observed in the mesenteric veins and portal vein, in addition to extraintestinal gas if there is perforation. (Figs. 9 and 10)<sup>37</sup> However, it must be borne in mind that pneumatosis is not a specific finding of ischaemia, and it may be seen in various non-ischaemic

conditions.<sup>76</sup> Therefore, these findings should be interpreted with caution, taking into consideration that isolated intestinal pneumatosis with no other findings of ischaemia should not trigger a definitive diagnosis of intestinal ischaemia.<sup>61</sup>

In MVT, trabeculation of mesenteric fat and ascites (Figs. 2 and 3) are present in almost all patients; therefore, they are not necessarily suggestive of disease severity.<sup>61</sup> In cases with irreversible infarction pneumatosis, portomesenteric venous gas and extraintestinal gas may also be seen; the latter appears when there is perforation of the affected loop.<sup>37</sup>

In NOMI, trabeculation of mesenteric fat and ascites may be observed; as in arterial occlusive mesenteric ischaemia, it appears only when there is reperfusion, transmural infarction and/or intestinal perforation.<sup>43</sup>

### Use of imaging tests in therapeutic management

Imaging studies play a very important role in AMI diagnosis and treatment planning. They enable visualisation of the cause of ischaemia and assessment of the extent of intestinal impairment.<sup>49</sup> They are essential to taking a proper therapeutic approach, which is different in occlusive and non-occlusive forms. They also aid in evaluating treatment effectiveness and guide surgical excision when radiological signs of irreversible necrosis of the intestinal tract are detected.<sup>43</sup> A therapeutic alternative in cases in which this necrosis does not occur is endovascular management. This can be applied in ischaemia caused by embolism or thrombosis, where fibrinolytic drugs and vasodilators such as streptokinase, urokinase and recombinant tissue plasminogen activator are infused, or mechanical devices such as balloon catheters and endoprotheses are used, and to cases of ischaemia due to low output, which seem to benefit from infusion of vasodilators such as papaverine.<sup>9</sup>



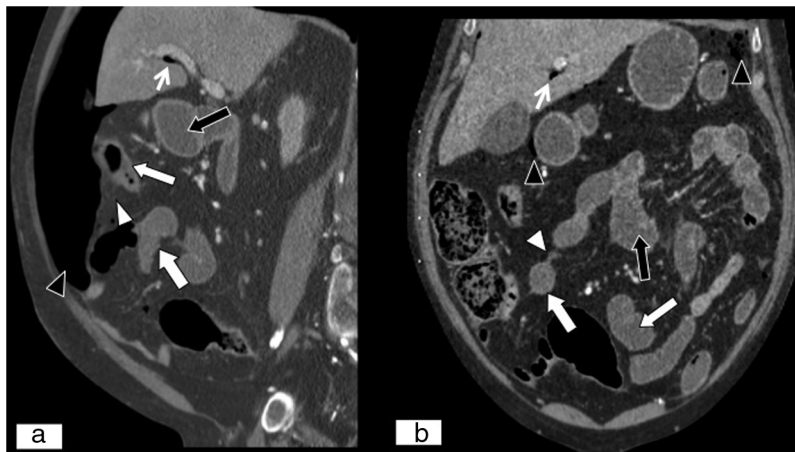

**Figure 10** Ischaemic intestinal perforation. MPR on a sagittal plane (A) and MPR on a coronal plane (B), from an abdominal and pelvic CT scan with iodinated intravenous contrast in a portal phase. Loops of small intestine with abundant fluid content in relation to paralytic ileus (black arrows). Loops of small intestine with limited parietal uptake (white arrows) and a thin sheet of adjacent free liquid (white arrow tips). Pneumoperitoneum (black arrow tips) and periportal gas (thin white arrows).

## Conclusion

Acute mesenteric ischaemia represents an abdominal emergency with a high mortality rate. Early diagnosis and treatment are essential for improving the patient's prognosis. As symptoms and laboratory tests are non-specific, radiologists play a critical role in its diagnosis; MDCT with contrast is the imaging technique of choice. This technique enables determination of the suspected aetiology (occlusive causes [embolism or arterial or venous thrombosis] or non-occlusive causes [low output]), offers indications of severity (detection of signs of intestinal wall ischaemia, ascites, trabeculation of mesenteric fat, pneumatosis, pneumoperitoneum and/or portomesenteric gas) and helps in treatment planning (surgery or endovascular treatment). Therefore, it is essential for radiologists to be familiar with vascular and intestinal mesenteric anatomy, as well as the pathophysiology, epidemiology, risk factors, signs and symptoms, and imaging findings characteristic of the different aetiologies of AMI.

## Authors' contributions

1. Study integrity: RNC, LMC, AEC and DIM.
2. Study concept: RNC, LMC, AEC and DIM.
3. Study design: RNC, LMC, AEC and DIM.
4. Data acquisition:
5. Data analysis and interpretation:
6. Statistical processing:
7. Literature search: RNC, LMC, AEC and DIM.
8. Drafting of the study: RNC, LMC, AEC and DIM.
9. Critical review of the manuscript with intellectually significant contributions:
10. Approval of the final version: RNC, LMC, AEC and DIM.

## Funding

None.

## Conflicts of interest

The study's promoter and first author, as well as all of the study's other authors, declare that there was no economic funding and that there were no conflicts of interest in the conduct of this study.

## Acknowledgements

We would like to express our appreciation for the support and assistance of all our colleagues who contributed to this study, in particular Marta Calvo Imirizaldu and Isabel Vivas Pérez, from the Radiology Department at the Clínica Universidad de Navarra [University Clinic of Navarre], for their iconographic contribution to this study. We would also like to thank Adrià Esplugues Vidal for his help and his capacity for making things easier.

## References

1. Acosta S. Epidemiology of mesenteric vascular disease: clinical implications. *Sem Vasc Surg.* 2010;23:4–8.
2. Menke J. Diagnostic accuracy of multidetector CT in acute mesenteric ischemia: systematic review and meta-analysis. *Radiology.* 2010;256:93–101.
3. Tilsed J, Casamassima A, Kurihara H, Mariani D, Martinez I, Pereira J, et al. ESTES guidelines: acute mesenteric ischaemia. *Eur J Trauma Emerg Surg.* 2016;42:253–70.
4. Henes F, Pickhardt P, Herzyk A, Lee S, Motosugi U, Derlin T, et al. CT angiography in the setting of suspected acute mesenteric ischemia: prevalence of ischemic and alternative diagnoses. *Abdom Radiol.* 2016;42:1152–61.
5. Kairaluoma MI, Karkola P, Heikkinen D. Mesenteric infarction. *Am J Surg.* 1977;133:188–93.
6. Heys SD, Brittenden J, Crofts TJ. Acute mesenteric ischaemia: the continuing difficulty in early diagnosis. *Postgrad Med J.* 1993;69:48–51.
7. Sitges-Serra A, Mas X, Roqueta F, Figueras J, Sanz F. Mesenteric infarction: an analysis of 83 patients with prognostic studies in

- 44 cases undergoing a massive small-bowel resection. *Br J Surg.* 1988;75:544–8.
8. Oldenburg WA, Lau LL, Rodenberg TJ, Edmonds HJ, Burger CD. Acute mesenteric ischemia: a clinical review. *Arch Intern Med.* 2004;164:1054–62.
  9. Cura Rodríguez J, Pedraza Gutiérrez S, Gayete Cara A. *Radiología esencial.* 1st ed. Madrid: Editorial Médica Panamericana; 2010.
  10. Boley SJ, Feinstein FR, Sammartano R, Brandt LJ, Sprayregen S. New concepts in the management of emboli of the superior mesenteric artery. *Surg Gynecol Obstet.* 1981;153:561–9.
  11. Heijkant T. Challenges in diagnosing mesenteric ischemia. *World J Gastroenterol.* 2013;19:1338.
  12. Klar E, Rahmanian PB, Bücken A, Hauenstein K, Jauch KW, Luther B. Acute mesenteric ischemia: a vascular emergency. *Dtsch Arztebl Int.* 2012;109:249–56.
  13. Bala M, Kashuk J, Moore E, Kluger Y, Biffi W, Gomes C, et al. Acute mesenteric ischemia: guidelines of the World Society of Emergency Surgery. *World J Emerg Surg.* 2017;12:38.
  14. Sandstrom C, Ingraham C, Monroe E, Johnson G. Beyond decreased bowel enhancement: acute abnormalities of the mesenteric and portal vasculature. *Abdom Imaging.* 2015;40:2977–92.
  15. Savlania A, Tripathi RK. Acute mesenteric ischemia: current multidisciplinary approach. *J Cardiovasc Surg (Torino).* 2017;58:339–50.
  16. Foley TR, Rogers RK. Endovascular therapy for chronic mesenteric ischemia. *Curr Treat Options Cardiovasc Med.* 2016;18:1–11.
  17. Lawson R. Mesenteric ischemia. *Crit Care Nurs Clin North Am.* 2018;30:29–39.
  18. Martinez JP, Hogan GJ. Mesenteric ischemia. *Emerg Med Clin North Am.* 2004;22:909–28.
  19. Gore RM, Yaghai V, Thakrar KH. Imaging in intestinal ischemic disorders. *Radiol Clin North Am.* 2008;46:845–75.
  20. Baixauli J, Kiran RP, Delaney CP. Investigation and management of ischemic colitis. *Cleve Clin J Med.* 2003;70:920–30.
  21. Carver T, Vora R, Taneja A. Mesenteric ischemia. *Crit Care Clin.* 2016;32:155–71.
  22. Walker TG. Mesenteric vasculature and collateral pathways. *Semin Interv Radiol.* 2009;26:167–74.
  23. Dhatt H, Behr S, Miracle A, Wang Z, Yeh B. Radiological evaluation of bowel ischemia. *Radiol Clin North Am.* 2015;53:1241–54.
  24. Sise MJ. Acute mesenteric ischemia. *Surg Clin North Am.* 2014;94:165–81.
  25. Wiesner W, Khurana B, Ji H, Ros PR. CT of acute bowel ischemia. *Radiology.* 2003;226:635–50.
  26. Haglund U, Bergqvist D. Intestinal ischemia: the basics. *Langenbecks Arch Surg.* 1999;384:233–8.
  27. Longo WE, Ballantyne GH, Gusberg RJ. Ischemic colitis: patterns and prognosis. *Dis Colon Rectum.* 1992;35:726–30.
  28. Whitehead R. The pathology of ischemia of the intestines. *Pathol Annu.* 1976;11:1–52.
  29. Ball WS Jr, Seigel RS, Goldthron JF, Kosloske AM. Colonic strictures in infants following intestinal ischemia: treatment by balloon catheter dilatation. *Radiology.* 1983;149:469–71.
  30. Reilly P, Wilkins K, Fuh K, Haglund U, Bulkley G. The mesenteric hemodynamic response to circulatory shock: an overview. *Shock.* 2001;15:329–43.
  31. Lock G. Acute intestinal ischaemia. *Best Pract Res Clin Gastroenterol.* 2001;15:83–98.
  32. Bradbury AW, Brittenden J, McBride K, Ruckley CV. Mesenteric ischaemia: a multidisciplinary approach. *Br J Surg.* 1995;82:1446–59.
  33. Stoney RJ, Cunningham CG. Acute mesenteric ischemia – clinical update. *Surgery.* 1993;114:489–90.
  34. Wyers M. Acute mesenteric ischemia: diagnostic approach and surgical treatment. *Semin Vasc Surg.* 2010;23:9–20.
  35. Acosta S, Ogren M, Sternby NH, Bergqvist D, Bjorck M. Clinical implications for the management of acute thromboembolic occlusion of the superior mesenteric artery: autopsy findings in 213 patients. *Ann Surg.* 2005;241:516–22.
  36. Mansour MA. Management of acute mesenteric ischemia. *Arch Surg.* 1999;134:328–30.
  37. Kanasaki S, Furukawa A, Fumoto K, Hamanaka Y, Ota S, Hirose T, et al. Acute mesenteric ischemia: multidetector CT findings and endovascular management. *Radiographics.* 2018;38:945–61.
  38. Ruotolo RA, Evans SR. Mesenteric ischemia in the elderly. *Clin Geriatr Med.* 1999;15:527–57.
  39. Levine JS, Jacobson ED. Intestinal ischemic disorders. *Dig Dis.* 1995;13:3–24.
  40. Brandt L, Boley S, Goldberg L, Mitsudo S, Berman A. Colitis in the elderly. A reappraisal. *Am J Gastroenterol.* 1981;76:239–45.
  41. Harnik I, Brandt L. Mesenteric venous thrombosis. *Vasc Med.* 2010;15:407–18.
  42. Trompeter M, Brazda T, Remy CT. Non-occlusive mesenteric ischemia: etiology, diagnosis, and interventional therapy. *Eur Radiol.* 2002;12:1179–87.
  43. Mazzei M, Volterrani L. Nonocclusive mesenteric ischaemia: think about it. *Radiol Med.* 2015;120:85–95.
  44. Berland T, Oldenburg W. Acute mesenteric ischemia. *Curr Gastroenterol Rep.* 2008;10:341–6.
  45. Burns BJ, Brandt LJ. Intestinal ischemia. *Gastroenterol Clin North Am.* 2003;32:1127–43.
  46. Cudnik MT, Darbha S, Jones J, Macedo J, Stockton SW, Hiestand BC. The diagnosis of acute mesenteric ischemia: a systematic review and meta-analysis. *Acad Emerg Med.* 2013;20:1087–100.
  47. Kumar S, Sarr MG, Kamath PS. Mesenteric venous thrombosis. *N Engl J Med.* 2001;345:1683–8.
  48. McKinsey JF, Gewertz BL. Acute mesenteric ischemia. *Surg Clin North Am.* 1997;77:307–18.
  49. Palma Baro A, Caldevilla Bernardo D, Parrondo Muiños C. Isquemia mesentérica: actualización de nuevas técnicas diagnósticas para una vieja enfermedad y revisión de signos radiológicos. *SEMERGEN.* 2013;39:279–81.
  50. Yikilmaz A, Karahan O, Senol S, Tuna I, Akyildiz H. Value of multislice computed tomography in the diagnosis of acute mesenteric ischemia. *Eur J Radiol.* 2011;80:297–302.
  51. Evennett NJ, Petrov MS, Mittal A, Windsor JA. Systematic review and pooled estimates for the diagnostic accuracy of serological markers for intestinal ischemia. *World J Surg.* 2009;33:1374–83.
  52. Matsumoto S, Sekine K, Funaoka H, Yamazaki M, Shimizu M, Hayashida K, et al. Diagnostic performance of plasma biomarkers in patients with acute intestinal ischaemia. *Br J Surg.* 2014;101:232–8.
  53. Poeze M, Froon AH, Greve JW, Ramsay G. D-lactate as an early marker of intestinal ischaemia after ruptured abdominal aortic aneurysm repair. *Br J Surg.* 1998;85:1221–4.
  54. McCarthy E, Little M, Briggs J, Sutcliffe J, Tapping C, Patel R, et al. Radiology and mesenteric ischaemia. *Clin Radiol.* 2015;70:698–705.
  55. Wolf EL, Sprayregen S, Bakal CW. Radiology in intestinal ischemia, Plain film, contrast, and other imaging studies. *Surg Clin North Am.* 1992;72:107–24.
  56. Oliva IB, Davarpanah AH, Rybicki FJ, Desjardins B, Flamm SD, Francois CJ, et al. ACR appropriateness criteria® imaging of mesenteric ischemia. *Abdom Imaging.* 2013;38:714–9.
  57. Shih MC, Hagspiel KD. CTA and MRA in mesenteric ischemia: Part 1, role diagnostic and differential diagnostic. *Am J Roentgenol.* 2007;188:452–61.
  58. Montoro MA, Sans M. Isquemia intestinal. In: Ponce García J, editor. *Tratamiento de las enfermedades gastroenterológicas.* 3.ª ed. Barcelona: Elsevier-Doyma; 2011. p. 389–400.

59. Meaney JF. Non-invasive evaluation of the visceral arteries with magnetic resonance angiography. *Eur Radiol.* 1999;9:1267–76.
60. Ramos-Clemente MT, Rodríguez C, Rivas M, Girón JA. Patología del mesenterio. Isquemia intestinal. Malformaciones intestinales. Lesiones vasculares del intestino delgado. *Medicine.* 2012;11:231–8.
61. Lee SS, Park SH. Computed tomography evaluation of gastrointestinal bleeding and acute mesenteric ischemia. *Radiol Clin N Am.* 2013;51:29–43.
62. Kirkpatrick ID, Kroeker MA, Greenberg HM. Biphasic CT with mesenteric CT angiography in the evaluation of acute mesenteric ischemia: initial experience. *Radiology.* 2003;229:91–8.
63. Furukawa A, Kanasaki S, Kono N, Wakamiya M, Tanaka T, Takahashi M, et al. CT diagnosis of acute mesenteric ischemia from various causes. *Am J Roentgenol.* 2009;192:408–16.
64. Horton KM, Fishman EK. Multidetector CT angiography in the diagnosis of mesenteric ischemia. *Radiol Clin North Am.* 2007;45:275–88.
65. Moschetta M, Telegrafo M, Rella L. Multi-detector CT features of acute intestinal ischemia and their prognostic correlations. *World J Radiol.* 2014;6:130–8.
66. Lestra T, Mulé S, Millet I, Carsin-Vu A, Taourel P, Hoeffel C. Applications of dual energy computed tomography in abdominal imaging. *Diagn Interv Imaging.* 2016;97:593–603.
67. Murray N, Darras KE, Walstra FE, Mohammed MF, McLaughlin PD, Nicolaou S. Dual-energy CT in evaluation of the acute abdomen. *Radiographics.* 2019;39:264–328.
68. Darras KE, McLaughlin PD, Kang H, Black B, Walshe T, Chang SD, et al. Virtual monoenergetic reconstruction of contrast-enhanced dual energy CT at 70 keV maximizes mural enhancement in acute small bowel obstruction. *Eur J Radiol.* 2016;85:950–6.
69. Potretzke TA, Brace CL, Lubner MG, Sampson LA, Willey BJ, Lee FT Jr. Early small-bowel ischemia: dual-energy CT improves conspicuity compared with conventional CT in a swine model. *Radiology.* 2015;275:119–26.
70. Patel BN, Alexander L, Allen B, Berland L, Borhani A, Mileto A, et al. Dual-energy CT workflow: multi-institutional consensus on standardization of abdominopelvic MDCT protocols. *Abdom Radiol (NY).* 2017;42:676–87.
71. Purysko AS, Primak AN, Baker ME, Obuchowski NA, Remer EM, John B, et al. Comparison of radiation dose and image quality from single-energy and dual-energy CT examinations in the same patients screened for hepatocellular carcinoma. *Clin Radiol.* 2014;69:538–44.
72. Jepperson MA, Cernigliaro JG, Ibrahim El SH, Morin RL, Haley WE, Thiel DD. In vivo comparison of radiation exposure of dual-energy CT versus low-dose CT versus standard CT for imaging urinary calculi. *J Endourol.* 2015;29:141–6.
73. Lee SS, Ha HK, Park SH, Choi EK, Kim AY, Kim JC, et al. Usefulness of computed tomography in differentiating transmural infarction from nontransmural ischemia of the small intestine in patients with acute mesenteric venous thrombosis. *J Comput Assist Tomogr.* 2008;32:730–7.
74. Bradbury MS, Kavanagh PV, Bechtold RE, Chen MY, Ott DJ, Regan JD, et al. Mesenteric venous thrombosis: diagnosis and noninvasive imaging. *Radiographics.* 2002;22:527–41.
75. Siegelman S, Sprayregen S, Boley S. Angiographic diagnosis of mesenteric arterial vasoconstriction. *Radiology.* 1974;112:533–42.
76. St Peter SD, Abbas MA, Kelly KA. The spectrum of pneumatosis intestinalis. *Arch Surg.* 2003;138:68–75.